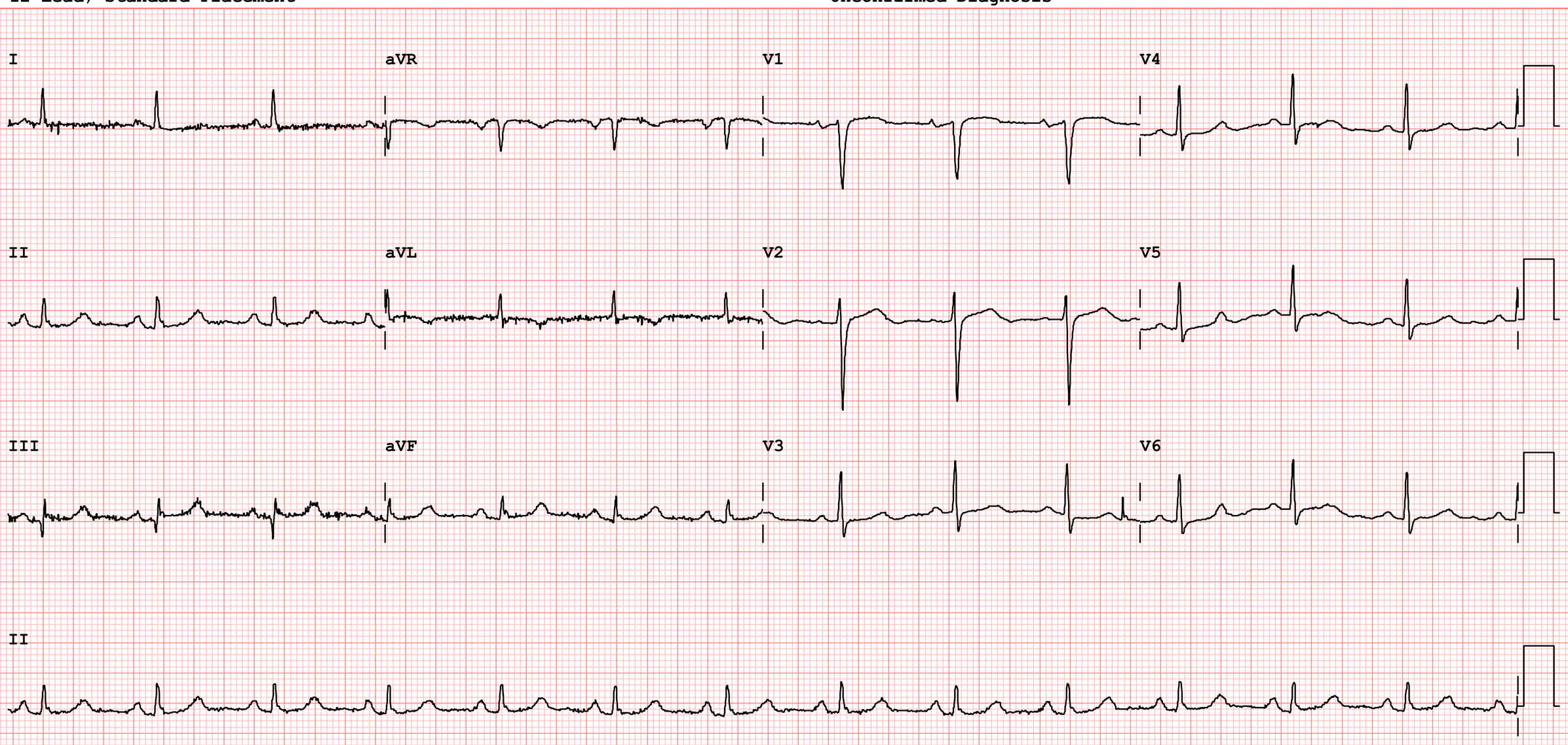
DASARI UPENDERAMMA 19/12/2022 09:59:00

74 Years Female SRINIVASA HEART CENTRE,HNK,WGL.

Rate	80	. SINUS RHYTHM	normal P axis, V-rate 50- 99
RR	750	. VENTRICULAR PREMATURE COMPLEX	V complex w/ short R-R interval
PR	161	. MINIMAL ST ELEVATION, ANTERIOR LEADS	ST >0.10mV, V1-V4
QRSD	100		
QT	381		
QTcB	440		
QTcF	419		
--AXIS--			
P	57		
QRS	39		
T	89		

- OTHERWISE NORMAL ECG -

12 Lead; Standard Placement Unconfirmed Diagnosis



Device: Speed: 25 mm/sec Limb: 10 mm/mV Chest: 10.0 mm/mV F 60~ 0.15-150 Hz 100B CL P?